

RESEARCH

Open Access



Morphologic Analysis of Condyle among Different Disc Status in the Temporomandibular Joints by Three-dimensional Reconstructive Imaging: A Preliminary Study

Chen-xi Li^{1,3,4*†}, Xu Liu^{1,3,4†}, Zhong-cheng Gong^{1,3,4*}, Sakendeke Jumatai^{2,3,4} and Bin Ling^{1,3,4}

Abstract

Objectives: Morphological study is a common approach in the field of anterior disc displacement (ADD) pathology; however, analysis based on three-dimensional reconstructive imaging has not been investigated. This study investigated the association between ADD and the status of the mandibular condyle and articular fossa.

Methods: Thirty-four patients were divided into three groups: normal articular disc position (NADP), anterior disc displacement with reduction (ADDwR), and anterior disc displacement without reduction (ADDwoR). Multiple grouped comparisons of three different disc statuses were performed by Kruskal–Wallis H test and variance analysis respectively. Receiver-operating characteristic curve was plotted to assess the diagnostic efficacy of the morphological parameters. Multivariate logistic regression analysis was used to investigate the interfering factors of ADD.

Results: The condylar volume (CV) and condylar superficial area (CSA) in the NADP, ADDwR, and ADDwoR groups exhibited obvious changes ($P < 0.05$). Both CV and superior joint space (SJS) presented a good diagnostic accuracy for NADP-ADDwoR [area under the curve (AUC)_{CV} = 0.813; AUC_{SJS} = 0.855], and ADDwR-ADDwoR (AUC_{CV} = 0.858; AUC_{SJS} = 0.801). CSA presented a good diagnostic accuracy for ADDwR-ADDwoR (AUC = 0.813). A multivariate logistic ordinal regression model showed that the CV [odds ratio (OR) = 1.011; regression coefficient (RC) = 0.011, $P = 0.018$], SJS (OR, 8.817; RC = 2.177; $P < 0.001$), and medial joint space (MJS) (OR, 1.492; RC = 0.400; $P = 0.047$) had a significantly impact on the groups.

Conclusion: CV, CSA, SJS, and MJS were significantly associated with the different disc status, and the condyle in ADD exhibited 3-dimensionally altered dimensions. They could be considered as promising biometric markers to assess the ADD.

[†]Chen-xi Li and Xu Liu contributed equally to this work

*Correspondence: lichenxiuke@gmail.com; gump0904@aliyun.com

¹ Oncological Department of Oral and Maxillofacial Surgery, Xinjiang Medical University Affiliated First Hospital, No.137 Liyushan South Road, Urumqi 830054, People's Republic of China

Full list of author information is available at the end of the article



© The Author(s) 2022. **Open Access** This article is licensed under a Creative Commons Attribution 4.0 International License, which permits use, sharing, adaptation, distribution and reproduction in any medium or format, as long as you give appropriate credit to the original author(s) and the source, provide a link to the Creative Commons licence, and indicate if changes were made. The images or other third party material in this article are included in the article's Creative Commons licence, unless indicated otherwise in a credit line to the material. If material is not included in the article's Creative Commons licence and your intended use is not permitted by statutory regulation or exceeds the permitted use, you will need to obtain permission directly from the copyright holder. To view a copy of this licence, visit <http://creativecommons.org/licenses/by/4.0/>. The Creative Commons Public Domain Dedication waiver (<http://creativecommons.org/publicdomain/zero/1.0/>) applies to the data made available in this article, unless otherwise stated in a credit line to the data.

Keywords: Temporomandibular joint disorders, Articular disc, Mandibular condyle, Cone beam computed tomography, Magnetic resonance imaging, Theoretical model

Introduction

Temporomandibular joint disorders (TMD) comprise several oral and maxillofacial diseases and frequently occur in young and middle-aged individuals. TMD affects up to 15% of adults, with a peak incidence at 20–40 years of age [1, 2]. Anterior disc displacement (ADD) occurs in people of all ages, with a high prevalence in women aged 20–40 years, resulting in clicking, joint pain, limited range of mouth opening, masticatory difficulty, mandible dysfunction, and so on [3–5].

The temporomandibular joint (TMJ) comprises soft tissue (e.g., articular disc, capsule, intracapsular ligament, extracapsular ligament) and the osseous structure; because of its complex anatomy and biomechanics, it is susceptible to pathological changes [6]. The articular disc of the TMJ is a slim, oblong plate comprising coarse nonvascular connective cells located between the condyle of the jaw and mandibular fossa. Unlike the disc itself, the retrodiscal tissue is vascular and highly innervated. Therefore, the retrodiscal tissue is often a major contributor to edema and hyperemia with ADD without reduction because of its repetitive impingement of the condyle and high tension of the stretching ligament [7], resulting in pain with speaking and eating. Furthermore, because an altered or misaligned disk–condyle structural relationship is maintained during mandibular translation, ADD without reduction can often include a history of jaw clicking with the sudden onset of the limited ability to open the mouth in the absence of clicking; therefore, its clinical characteristics include mandibular deviation to the affected side when opening the mouth and marked limited lateral movement to the opposite side [8]. When the biochemical and biomechanical loads tremendously exceed the normal levels that the temporomandibular disc can withstand, it will perforate (this occurs easily at the bilaminar zone). The cause of ADD without reduction remains unclear, but it likely comprises psychological factors, abnormal dental occlusion, immunological anomalies, and parafunctional habits [2, 9]. Several studies have examined the natural course of disc position and configuration in nonreducing ADD [10–14], showing persistent existence of disc displacement, continued disc deformity and probably accelerated bone change. Besides, Cai et al. [12] previous study showed the disc would likely become more anteriorly displaced and shortened, and reducing ADD could turn into nonreducing ADD. Clinically, ADD (with or without reduction) involves degenerative manifestations, mainly in the mandibular condyle and

articular disc; furthermore, the morphological damage of these is associated with the development of ADD [15]. Magnetic resonance imaging (MRI) is the gold standard for visualizing the articular disc morphology and position. However, MRI is not useful for postprocessing image reorientation, allows for relatively few axial views, and has low spatial resolution; therefore, issues with bony components, such as the mandibular condyle, are missed by MRI [16]. Several studies have found that there is a certain relationship between the condylar dimension and ADD; however, most results of those studies only apply to MRI assessments [17, 18]. Additionally, it is well-known that cone beam computed tomography (CBCT) is superior to multidetector computed tomography (MDCT) for scanning and imaging the bony structures of the TMJ. CBCT provides clearer images, more images with higher quality, requires shorter acquisition time, involves a lower radiation dose, and is less expensive [19].

The purpose of this imaging study was to quantitatively evaluate changes in the morphology and inclination of the mandibular condyle among different position of the articular disc, as well as analyzing the influential factors of changes in disc status, to achieve more insights into the natural course of ADD of the TMJ. The hypothesis proposed herein refers to that the alterations of mandibular condyle may dictate the risk level for disc displacement.

Patients and methods

Study design

To address the research purpose, the investigators designed and implemented a cross-sectional retrospective study. The study population was composed of all patients presenting for evaluation and management of TMJ ADD recruiting from the Temporomandibular Joint Specialist Clinic, The First Affiliated Hospital of Xinjiang Medical University, China, between March 2018 and May 2021. The study protocol was approved by the Ethics Committee of the Stomatological School of Xinjiang Medical University, The First Affiliated Hospital of Xinjiang Medical University (approval no. K202108-25) and followed the principles outlined in the Declaration of Helsinki. Informed consent was provided by all families. All data generated or analyzed during this study are included in this published article.

According to the *Research Diagnostic Criteria for Temporomandibular Disorders* (RDC/TMD) [20], the diagnostic key points of ADD include the following: TMJ clicking sounds or noises during different time phases of

opening and closing movements; various degrees of limitation in opening the mouth; mandible deflection when opening the mouth; and pain confined to the TMJ area at rest and during function.

Study sample

Inclusion criteria

The inclusion criteria were as follows: ADD with or without reduction that had not been treated previously; no history of infection, trauma, and tumor in the otic area or TMJ; ability to undergo plain and enhanced MRI examinations; high-resolution CBCT scan of the TMJ within 3 months of the MRI examination; and willingness to accept our medical treatment.

Exclusion criteria

Patients who met any of the following criteria were excluded: obvious organ dysfunction or organ failure; radiographic examination showed organic lesions in the TMJ; a history of osteoarthritis involved with the TMJ (e.g., juvenile idiopathic arthritis); congenital cranio-maxillo-facial anomalies (e.g., condylar hypertrophy) and/or any other TMJ disease; and contraindications for MRI and CBCT examinations.

MR image acquisition

A 3-Tesla system equipped with the multichannel transcranial magnetic stimulation/MRI head-neck coil array (MAGNETOM Aera; Siemens Healthineers, Erlangen, Germany) was used during the resting-state functional MRI examination of the bilateral TMJ without sedatives or intravenous contrast medium. The patient was kept in the supine position so that the Frankfurt horizontal plane was perpendicular to the table surface. Scanning was performed in the oblique sagittal (wide open and closed mouth), axial (wide open and closed mouth), and coronal (closed mouth) planes so that the projection angle was in line with Schüller's position. Fast spin echo sequences using T1-weighted imaging, T2-weighted imaging, and proton density-weighted imaging generating contiguous sections of 20 axial slices, 15 coronal slices, and 18 sagittal slices, respectively, were used to evaluate different TMJ segments. The technical parameters for T1-weighted imaging, T2-weighted imaging, and proton density-weighted imaging, respectively, were as follows: repetition time (TR)=700 ms, echo time (TE)=10 ms, flip angle=120°, field of view (FOV)=25.6 cm × 25.6 cm, matrix=256 × 256, number of acquisitions=1, slice thickness=2 mm, and slice gap=0.2 mm; TR/TE=5000 ms/92.5 ms, flip angle=120°, FOV=21 cm × 21 cm, matrix=320 × 288, number of acquisitions=2, slice thickness=3 mm, and

slice gap=4 mm; and TR/TE=3000 ms/64 ms, flip angle=120°, FOV=14 cm × 14 cm, matrix=288 × 192, number of acquisitions=2, slice thickness=2 mm, and slice gap=1 mm. All imaging protocols were identical for all patients. All magnetic resonance images were analyzed by two clinicians (a radiologist and an oral and maxillofacial specialist).

CBCT image acquisition

All patients underwent high-resolution CBCT of the TMJ under uniform conditions. A head positioner and cursor positioning system were used to position the midsagittal plane of the face of the patient vertical to the ground and the Frankfurt horizontal plane parallel to the ground. Patients remained immobile in the mandibular postural position (binocular smooth inspect facing forward, no chewing, no swallowing, no speaking, and the upper and lower dentitions naturally maintaining the intercuspal position) during the scanning procedure. The technical parameters were as follows: tube voltage, 85 kilovolt peak; effective tube current, 7 mA; thickness layer of the scanning process, 0.15 mm; reconstructed slice thickness, 0.625 mm; reconstructive interval, 0.5 mm; revolution speed, 1 s/rotation; and matrix, 512 × 512. The CBCT protocol included the GALILEOS® COMFORT-PLUS (Sirona Dental Systems GmbH, Bensheim, Germany) unit with a FOV of 20 × 19 cm, isotropic voxels of 0.3 mm in the axial slice thickness, and 15 s of total scanning time (Additional file 1).

Processing of imaging materials and data measurements

A picture archiving and communication system workstation created the TMJ MRI data. All MRI performed using the DICOM format were processed using ImageJ software version 1.52 (National Institutes of Health, Bethesda, Maryland, USA) to classify the following three subtypes based on the TMJ disc location [21]: normal articular disc position (NADP); ADD with reduction (ADDwR); and ADD without reduction (ADDwoR) (Fig. 1A–E).

CBCT images were exported to the SIDEXIS XG Digital Radiography system (Sirona Dental Systems GmbH, Bensheim, Germany) and imported to Mimics software version 19.0 (Materialise Inc., Leuven, Belgium) for 3D plane reorientation and reconstruction. The 3D parameterized modeling was performed by reorienting every plane, setting the grayscale thresholds (226–3071 HU), determining the condyle boundary (Fig. 2A, B), completing 3D reconstruction of the condyle (Fig. 3A, B), and completing 3D reconstruction of the glenoid fossa (Fig. 4A–D).

Using the reconstructed 3D model, 3-matic Research software version 11.0 (Materialise Inc., Leuven, Belgium),

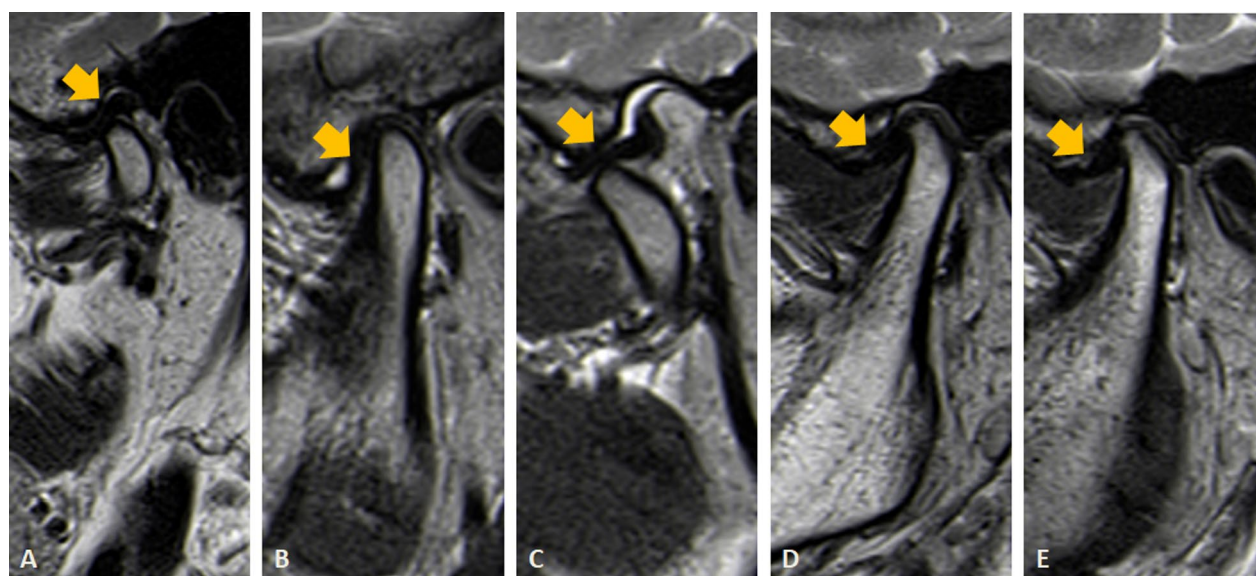

Fig. 1 Different functional types of anterior disc displacement of the temporomandibular joint (TMJ) according to oblique sagittal proton density-weighted imaging (PDWI) (indicated by arrows). **A.** Normal articular disc position (NADP). **B** and **C.** Anterior disc displacement with reduction (ADDwR). **D** and **E.** Anterior disc displacement without reduction (ADDwoR). **B** and **D.** Closed mouth position. **C** and **E.** Wide open position

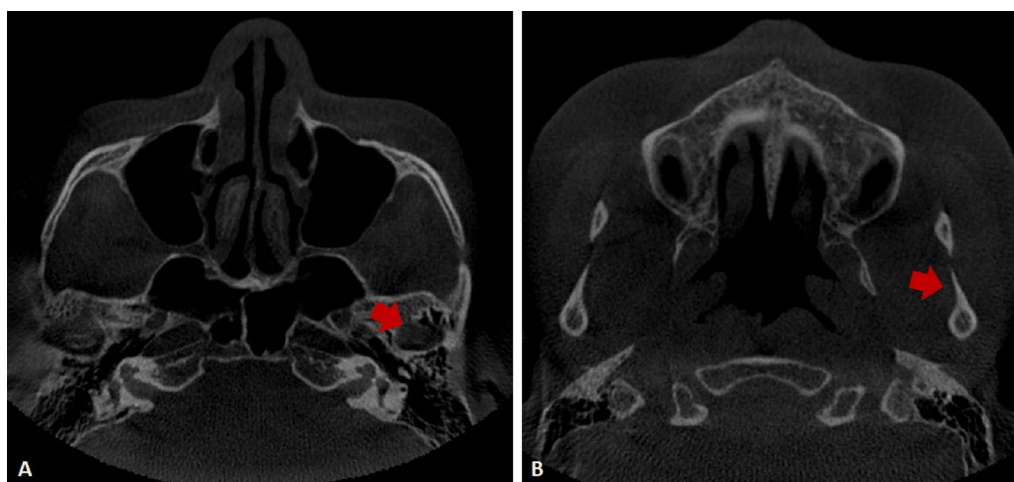

Fig. 2 Determination of the condylar boundary in the coronal plane. **A.** Appearance of the first high-density shadow defined as the top of the condyle. **B** First separation of the coracoid process and condyle is regarded as the bottom of the condyle

Geomagic Wrap 2017 (64bit) (Raindrop 3D Systems Inc., Wilmington, North Carolina, USA), and Mimics software version 19.0 (Materialise Inc., Leuven, Belgium), the following 10 representative morphological parameters were calculated and output automatically through the above measuring softwares: condylar volume (CV); condylar superficial area (CSA); fossa volume (FV); fossa superficial area (FSA); the proportion of the condylar volume in the articular fossa (CV%); the proportion of the condylar

superficial area in the articular fossa (CSA%). The definition of measured space is based on the spatial relationship between the condyle and the articular fossa. a. anterior joint space (AJS), the shortest distance between the front of condyle and the front of fossa; b. medial joint space (MJS), the shortest distance between the medial side of condyle and the medial side of fossa; c. posterior joint space (PJS), the shortest distance between the posterior side of condyle and the posterior side of articular

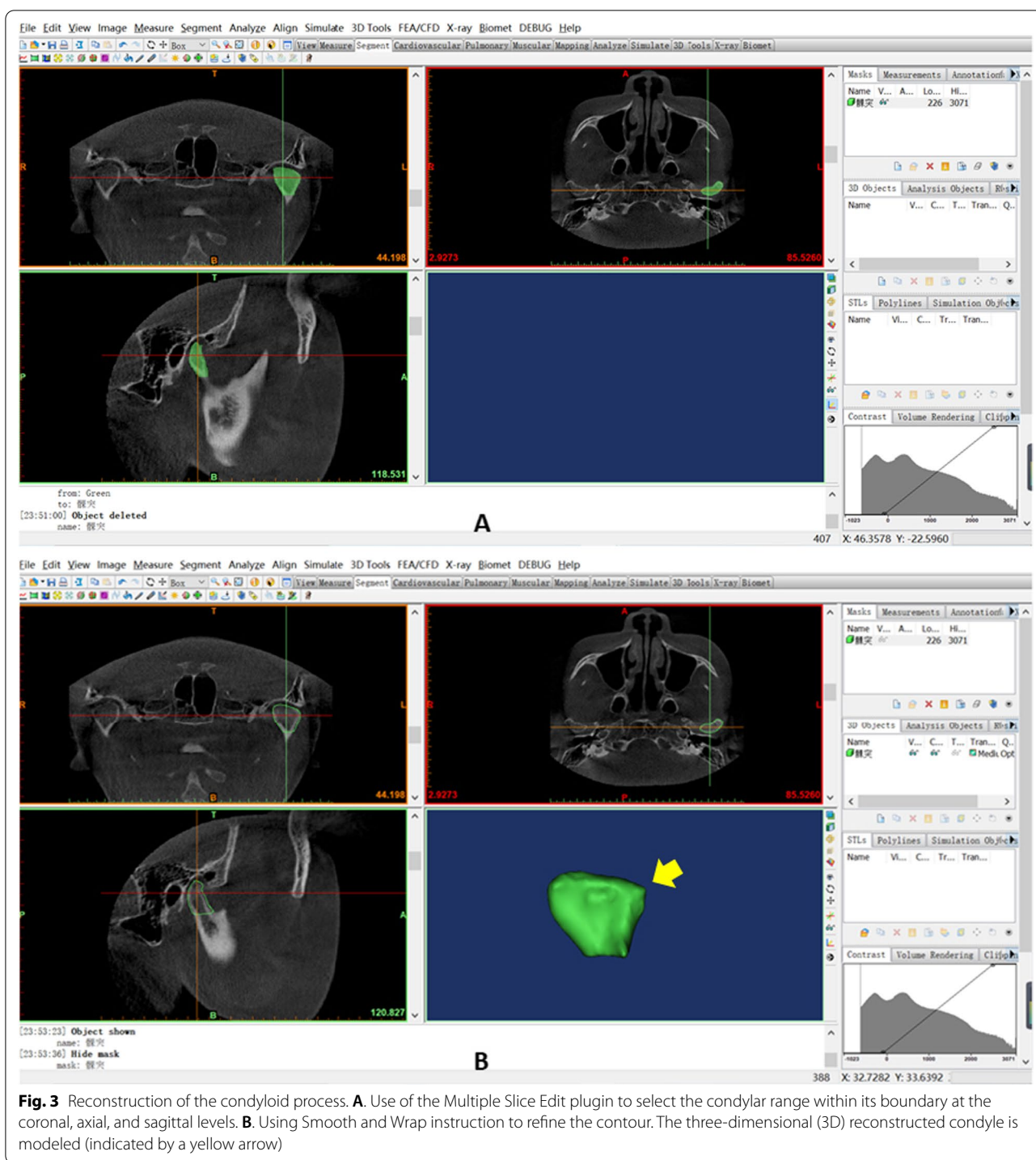

Fig. 3 Reconstruction of the condyloid process. **A.** Use of the Multiple Slice Edit plugin to select the condylar range within its boundary at the coronal, axial, and sagittal levels. **B.** Using Smooth and Wrap instruction to refine the contour. The three-dimensional (3D) reconstructed condyle is modeled (indicated by a yellow arrow)

fossa; d. superior joint space (SJS), the shortest distance from the uppermost point of the condyle to the articular fossa (Fig. 5A, B). Based on the reconstruction of condyle and fossa, the CV, CSA, FV, and FSA values were calculated and output automatically when double-clicked

on the icon in display interface (Fig. 5C, D); and, correspondingly, the CV% value was evaluated using the following formula: $CV\% = |CV_{condyle} - CV_{fossa}| \div CV_{condyle}$; the CSA% value was evaluated using the following formula: $CSA\% = |CSA_{condyle} - CSA_{fossa}| \div CSA_{condyle}$.



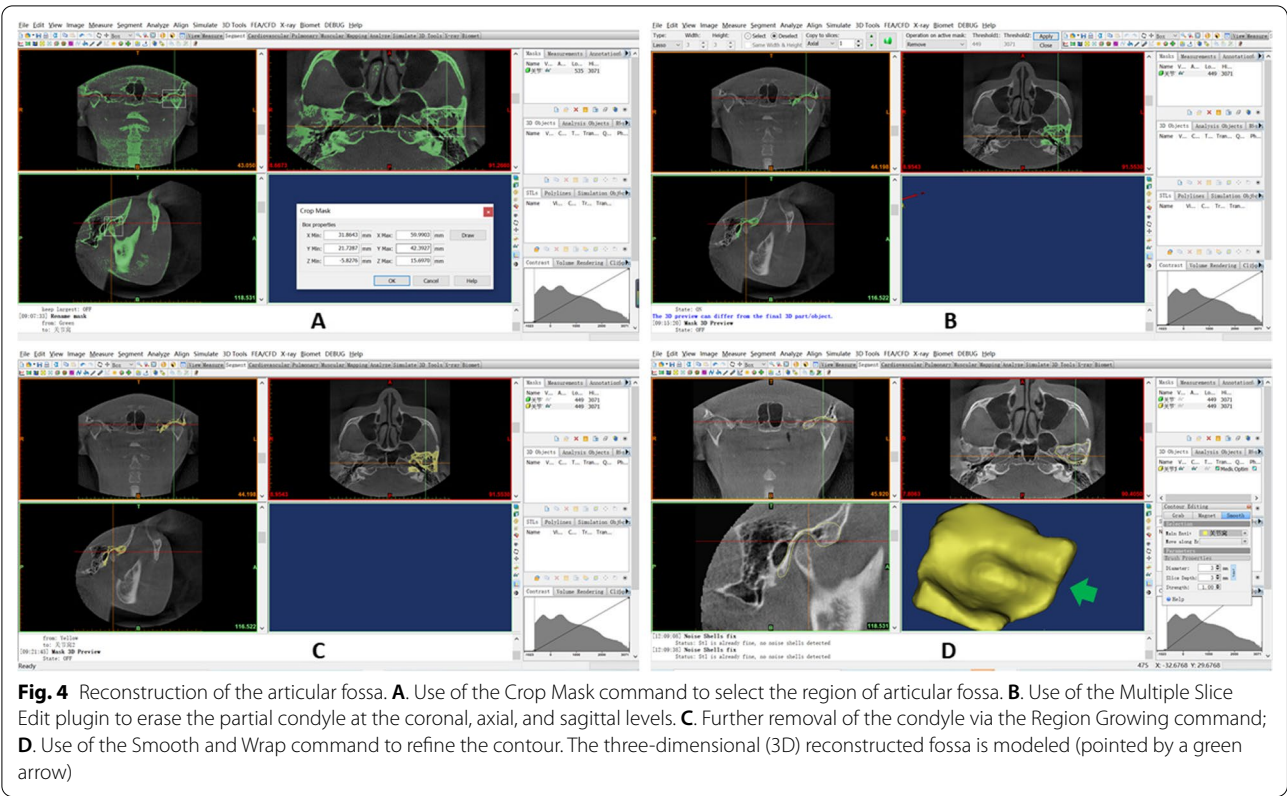

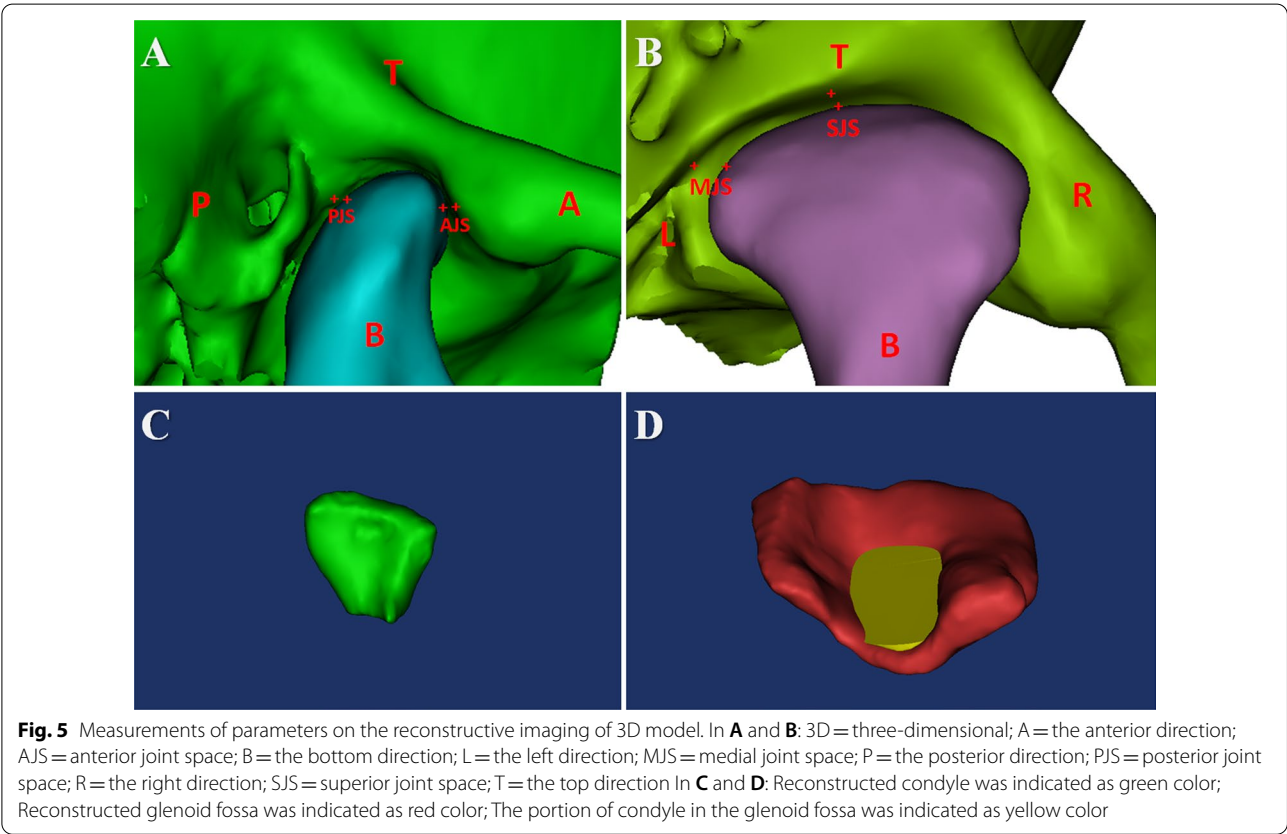

Statistical analysis

Statistical analysis was performed using Statistical Package for Natural Science (version 26.0; IBM SPSS; Armonk, New York, USA). The Kolmogorov–Smirnov test was used to verify the normality of all data. Normally distributed data are expressed as mean $\pm$ standard deviation (SD) ($\bar{x} \pm s$). Non-normally distributed data are presented as quartile (25th percentile, 75th percentile). Pairwise methods were used to perform multiple comparisons. The Kruskal–Wallis H test was performed for the non-normal data. A one-way analysis of variance followed by a least significant difference post hoc analysis was performed for normal data with homoscedasticity. Dunnett's T3 post hoc test was performed for normal data with heteroscedasticity. $P < 0.05$ was considered statistically significant. GraphPad Prism software version 6.0 (Graph Pad Software Inc., San Diego, California, USA) was used to plot values. The receiver-operating characteristic (ROC) curve was analyzed to assess the diagnostic efficacy of morphological parameters. By calculating the area under the curve (AUC), the diagnostic accuracy was graded as follows: excellent, 0.9–1.0; good, 0.8–0.9; fair, 0.7–0.8; poor, 0.6–0.7; and failure, 0.5–0.6 [22]. A multivariate logistic ordinal regression analysis was used to investigate factors associated with TMJ ADD. A predictive model was generated based on the results of the multivariate logistic ordinal regression analysis. R software version 4.0.4 (R Foundation for Statistical Computing, Vienna, Austria) was used for mathematical model construction.

Results

A total of 34 patients (68 joints) met the inclusion criteria. All the patients were affected unilaterally, in detail, 17 patients ADD with reduction, and 17 patients ADD without reduction. Therefore, a self-control grouping (affected and healthy side of TMJ) was determined. Patient age ranged from 16 to 51 years (average, 29.10 ± 8.94 years), and the female-to-male ratio was 5.8:1 (29 females, 5 males). For the duration of disease, most cases of TMJ ADD lasted more than 4 months ($N_{(ADDwR)} = N_{(ADDwoR)} = 13$). In regards to the occlusal interference, locked bite was the predominant factor ($N_{(ADDwR)} = 4$) for the ADD with reduction; the majority was third-molar elongation ($N_{(ADDwoR)} = 5$), followed by open bite ($N_{(ADDwoR)} = 3$) in the ADD without reduction (Table 1).

The Kolmogorov–Smirnov test result showed that the CSA, FV, FSA, CV%, CSA%, and MJS conformed to the Gaussian distribution (Sig > 0.05); however, the CV, SJS, AJS, and PJS data were non-normally distributed. The results of the pairwise comparisons among three different disc displacement types indicated that the CV was

Table 1 Clinical baselined information of patients

Parameters	Classification	ADDwR (N)	ADDwoR (N)
Gender	Male	2	3
	Female	15	14
Age (years)	≤ 20	2	6
	20~40	12	11
	≥ 40	3	0
Duration of disease (months)	< 4	4	4
	≥ 4	13	13
Occlusal interference	No obvious malocclusion	1	1
	Edge-to-edge bite	2	2
	Deep overbite	2	2
	Deep overjet	1	2
	Crossbite	2	1
	Open bite	2	3
	Locked bite	4	1
	Third-molar elongation	3	5
Total number	34	17	17

ADDwR Anterior disc displacement with reduction, ADDwoR Anterior disc displacement without reduction

significantly lower in the ADD without reduction group than in the NADP ($P = 0.001$) and ADD with reduction groups ($P = 0.001$). The CSA was also significantly in the ADD without reduction group than in the NADP ($P < 0.001$) and ADD with reduction groups ($P = 0.004$). The CV% and CSA% were statistically significant in the NADP (CV%: 22.435 ± 13.247 ; CSA%: 7.194 ± 5.798) and ADD without reduction (CV%: 30.165 ± 12.210 ; CSA%: 11.506 ± 5.827) groups (CV%: $F = 1.285$ and $P_{(NADP-ADDwoR)} = 0.016$; CSA%: $F = 3.066$ and $P_{(NADP-ADDwoR)} = 0.028$). The SJS of the NADP group (25th percentile, 1.435 mm; 75th percentile, 2.695 mm) was larger than that of the ADD without reduction group (25th percentile, 0.860 mm; 75th percentile, 1.315 mm). The SJS of the ADD with reduction group (25th percentile, 1.235 mm; 75th percentile, 2.345 mm) was also larger than that of the ADD without reduction group ($H = 15.141$; $P_{(NADP-ADDwoR)} < 0.001$; $P_{(ADDwR-ADDwoR)} = 0.005$). The MJS was statistically significantly different between the NADP group (5.072 ± 1.574 mm) and ADD with reduction group (3.682 ± 1.454 mm), as well as between the ADD with reduction group and ADD without reduction group (5.075 ± 1.761 mm) ($F = 4.281$; $P_{(NADP-ADDwR)} = P_{(ADDwR-ADDwoR)} = 0.015$) (Table 2).

Both the CV and SJS showed good diagnostic accuracy for the NADP and ADD without reduction groups (AUC

Table 2 Comparisons of morphological parameters of TMJ according to different disc displacement types

Variables	NADP	ADDwR	ADDwoR	P_{K-S} value	H or F value	Significance
CV (mm ³)	1566.775 2100.115	1424.365 2066.185	919.505 1642.935	0.029	15.046	$P_{(NADP-ADDwR)} = 0.890$ $P_{(NADP-ADDwoR)} = 0.001$ $P_{(ADDwR-ADDwoR)} = 0.001$
CSA (mm ²)	886.312 ± 206.735	846.356 ± 104.682	689.275 ± 124.039	0.147	8.009	$P_{(NADP-ADDwR)} = 0.446$ $P_{(NADP-ADDwoR)} < 0.001$ $P_{(ADDwR-ADDwoR)} = 0.004$
FV (mm ³)	652.068 ± 318.949	580.804 ± 193.351	642.784 ± 248.556	0.200	0.381	$P_{(NADP-ADDwR)} = 0.426$ $P_{(NADP-ADDwoR)} = 0.917$ $P_{(ADDwR-ADDwoR)} = 0.488$
FSA (mm ²)	583.897 ± 148.062	510.611 ± 101.293	543.922 ± 117.772	0.200	0.357	$P_{(NADP-ADDwR)} = 0.509$ $P_{(NADP-ADDwoR)} = 0.906$ $P_{(ADDwR-ADDwoR)} = 0.437$
CV%	22.435 ± 13.247	25.788 ± 16.479	30.165 ± 12.210	0.200	1.285	$P_{(NADP-ADDwR)} = 0.491$ $P_{(NADP-ADDwoR)} = 0.016$ $P_{(ADDwR-ADDwoR)} = 0.370$
CSA%	7.194 ± 5.798	7.729 ± 4.928	11.506 ± 5.827	0.200	3.066	$P_{(NADP-ADDwR)} = 0.779$ $P_{(NADP-ADDwoR)} = 0.028$ $P_{(ADDwR-ADDwoR)} = 0.052$
SJS (mm)	1.435 2.695	1.235 2.345	0.860 1.315	0.008	15.141	$P_{(NADP-ADDwR)} = 0.371$ $P_{(NADP-ADDwoR)} < 0.001$ $P_{(ADDwR-ADDwoR)} = 0.005$
AJS (mm)	0.820 1.765	1.190 2.850	0.950 2.530	0.006	1.368	$P = 0.505$
PJS (mm)	1.725 2.835	1.305 2.605	1.545 2.995	0.000	1.545	$P = 0.462$
MJS (mm)	5.072 ± 1.574	3.682 ± 1.454	5.075 ± 1.761	0.200	4.281	$P_{(NADP-ADDwR)} = 0.015$ $P_{(NADP-ADDwoR)} = 0.997$ $P_{(ADDwR-ADDwoR)} = 0.015$

ADDwR Anterior disc displacement with reduction, ADDwoR Anterior disc displacement without reduction, CV Condylar volume, CV% The proportion of condylar volume in the articular fossa, CSA Condylar superficial area, CSA% The proportion of the condylar superficial area in the articular fossa, FV Fossa volume, FSA Fossa superficial area, AJS Anterior joint space, K-S Kolmogorov–Smirnov, MJS Medial joint space, NADP Normal articular disc position, PJS Posterior joint space, SJS Superior joint space

Table 3 ROC analysis of the CV, CSA, SJS, and MJS among NADP, ADDwR, and ADDwoR

Significant parameters	AUC	95% CI	Cut-off value	Sensitivity (%)	Specificity (%)
CV					
NADP to ADDwoR	0.813	0.301–0.703	1676.485	64.7	94.1
ADDwR to ADDwoR	0.858	0.733–0.983	1683.210	70.6	94.1
CSA					
NADP to ADDwoR	0.789	0.636–0.941	725.44	82.4	70.6
ADDwR to ADDwoR	0.813	0.664–0.962	736.51	88.2	70.6
SJS					
NADP to ADDwoR	0.855	0.728–0.982	1.355	82.4	82.4
ADDwR to ADDwoR	0.801	0.654–0.948	1.205	88.2	58.8
MJS					
NADP to ADDwR	0.751	0.584–0.917	3.995	82.4	64.7
ADDwR to ADDwoR	0.723	0.546–0.900	2.580	82.4	52.6

ADDwR Anterior disc displacement with reduction, ADDwoR Anterior disc displacement without reduction, AUC Area under curve, CI Confidence interval, CV Condylar volume, CSA Condylar superficial area, MJS Medial joint space, NADP Normal articular disc position, ROC Receiver-operating characteristic, SJS Superior joint space

$CV = 0.813$; $AUC_{SJS} = 0.855$), and for the ADD with reduction and ADD without reduction groups ($AUC_{CV} = 0.858$; $AUC_{SJS} = 0.801$). The CSA showed good diagnostic

accuracy for the ADD with reduction and ADD without reduction groups ($AUC = 0.813$). The CSA showed fair diagnostic accuracy for the NADP and ADD without

Table 4 Multivariate logistic ordinal regression analysis of the CV, CSA, SJS, and MJS among NADP, ADDwR, and ADDwoR

Parameters	Item	RC value	SE	Z value	Wald χ^2	P value	OR value	95% CI
Dependent variable threshold	0.0	2.886	3.514	0.821	0.675	0.411	0.056	0.000 ~ 54.679
	1.0	5.300	3.608	1.469	2.158	0.142	0.005	0.000 ~ 5.881
Independent variable	CV	0.011	0.005	2.371	5.620	0.018	1.011	1.002 ~ 1.020
	CSA	-0.024	0.014	-1.775	3.152	0.076	0.976	0.950 ~ 1.003
	SJS	2.177	0.603	3.607	13.011	0.000	8.817	2.702 ~ 28.772
	MJS	0.400	0.202	1.982	3.928	0.047	1.492	1.004 ~ 2.216

ADDwR Anterior disc displacement with reduction, ADDwoR Anterior disc displacement without reduction, CI Confidence interval, CV Condylar volume, CSA Condylar superficial area, MJS Medial joint space, NADP Normal articular disc position, OR Odds ratio, RC Regression coefficient, SE Standard error, SJS Superior joint space

McFadden $R^2 = 0.420$

Cox and Snell $R^2 = 0.505$

Nagelkerke $R^2 = 0.569$

Table 5 Likelihood ratio test of the predictive model of multivariate logistic ordinal regression

Model	-2 Logarithmic likelihood value	χ^2 value	df	P value	AIC value	BIC value
Null model	112.058					
Final model	76.161	35.897	4	0.000	88.161	99.752

AIC Akaike information criterion, BIC Bayesian information criterion, df degrees of freedom

Table 6 Predictive accuracy of the multivariate logistic ordinal regression model

Item	Actual frequency	Predictive frequency	Predictive accuracy (%)
0.0	17	15	88.235
1.0	17	9	52.941
2.0	17	10	58.824
Total	51	34	66.667

reduction groups (AUC=0.789). The MJS showed fair accuracy for the NADP and ADD with reduction groups (AUC=0.751), and for the ADD with reduction and ADD without reduction groups (AUC=0.723) (Table 3).

The multivariate logistic ordinal regression analysis showed that the CV (odds ratio [OR], 1.011), CSA (OR, 0.976), SJS (OR, 8.817), and MJS (OR, 1.492) were risk factors in the ADD without reduction groups. Among them, the CV (regression Coefficient [RC]=0.011; $P=0.018$), SJS (RC=2.177; $P<0.001$) and MJS (RC=0.400; $P=0.047$) had a significantly positive impact on the groups, whereas the CSA (RC=-0.024, $P=0.076$) did not impact the groups (Table 4). Based on the results of the multivariate logistic ordinal regression analysis combined with logit probit, the CV, CSA, SJS, and MJS could be used to construct a mathematical model to predict ADD without reduction. The likelihood ratio test indicated that our model efficiently

predicted TMJ ADD ($\chi^2=35.879$; $P<0.001$) (Table 5) using the following equations: $\text{logit}[P(\text{Group} \leq 0.0)/(1 - P(\text{Group} \leq 0.0))] = 2.886 + 0.011 \cdot \text{CV} - 0.024 \cdot \text{CSA} + 2.177 \cdot \text{SJS} + 0.400 \cdot \text{MJS}$ and $\text{logit}[P(\text{Group} < = 1.0)/(1 - P(\text{Group} < = 1.0))] = 5.300 + 0.011 \cdot \text{CV} - 0.024 \cdot \text{CSA} + 2.177 \cdot \text{SJS} + 0.400 \cdot \text{MJS}$. The overall predictive accuracy of the model was 66.67%, indicating an acceptable fit (Table 6).

Discussion

As a crucial aspect of biomechanical research, morphological analyses have been widely used in clinical research because their intuitive understanding of the structural characteristics and simple method of obtaining data. The morphological study of TMJ has important application value in the field of TMD pathology [23]; however, most morphological studies and clinical diagnoses have been based on two-dimensional (2D) plane images. Some studies have explored evidence indicating that 3D measurements are better able to ensure the precision of the biometric results than 2D measurement. By comparing and analyzing the morphological parameters of the TMJ of asymptomatic patients using 2D and 3D measuring methods, it was observed that 2D examinations may be biased because of inaccurate positioning, which could lead to incorrect clinical diagnoses [24, 25]. Previous studies have

been limited to 2D evaluations of the TMJ [18, 26–28] or have studied only the changes in the condylar position after sagittal split ramus osteotomy in the 3D space [29, 30]. Some clinical observations have indicated a close relationship between condylar changes (e.g., distal inclination, decreased height) and TMJ ADD [31, 32]. Regrettably, it has not been definitely established which dimension of the condyle is influenced by ADD because most investigations used 2D images or MRI for analyses [18, 28]. However, it has been determined that the morphological changes are caused by regressive alterations in the condyles that are associated with ADD [33]. Furthermore, a few studies preliminarily explored the 3D morphological variations of the condylar dimensions using CBCT images; nevertheless, they did not define the status of TMJ ADD using MRI [16, 34]. The present study is the first to explore the changes in the dimensions of the condyle and glenoid fossa with regard to the TMJ ADD status by applying 3D stereoscopic models reconstructed from CBCT images. The results of the present study indicated that condyles with ADD are quantitatively different from condyles with NADP.

Before performing the biometric process, we examined and distinguished the resting-state functional MR images of the temporomandibular disc position to create precise subgroups. Our study showed that both the CV and CSA dimensions diminished from NADP to ADD without reduction, which explained that the abnormal position of the temporomandibular disc was in line with the degenerative alteration of the condyle. Insufficient CV can lead to anomalies of the relative position between the condyle and articular disc, which will lead to TMJ ADD and is consistent with the clinical symptoms of TMJ internal derangement. Additionally, the condylar alteration could cause ADD and other degenerative TMJ diseases [27, 35, 36], indirectly indicating that ADD with reduction would deteriorate to ADD without reduction if appropriate treatment was not administered, leading more serious symptoms such as articular disc perforation. This decreasing trend of CV and CSA were reflected in the ADD with reduction and ADD without reduction groups. The continually decreasing condyle would also change the stress direction/trajectory of the condyle, affect the stress distribution of the articular disc, and further aggravate TMD. Nebbe et al. [37] reported that ADD with reduction might accelerate disc deformity and condylar degeneration, resulting in mandibular dysmorphosis.

The available scientific literature regarding measuring the glenoid fossa is nonexistent. However, we were able to accurately determine the fossa-related parameters. In contrast to the CV and CSA, the FV and FSA were lower in the ADD with reduction group than in the

NADP group but higher in the ADD without reduction group. We considered that fossa attrition occurred with ADD with reduction because of the anomalous dynamic relationship among the condyle, disc, and fossa; however, the fossa might experience progressively compensatory growth during the transition from ADD with reduction to ADD without reduction. Although this was not statistically significant, this “irregularity” was still embodied by the objective values. The CV% and CSA% both increased gradually during the transformation from NADP to ADD with reduction to ADD without reduction, which explained how the displaced disc pushed the condyle to the articular fossa. Furthermore, during the early stage of the lesion, the temporomandibular disc is not completely deformed, and its location is in front of the condyloid process, pushing on the condyloid process with more force. The more obvious the pushing effect, the greater the proportion of condyle in the fossa. Correspondently, temporomandibular disc displacement involves the limited ability to open the mouth with ADD with reduction and with ADD without reduction in clinical practice.

The variations of all linear dimensions aligned closely with the TMJ ADD status. With progression from NADP to ADD with reduction to ADD without reduction, the displaced articular disc continuously pushes the condyloid process to the glenoid fossa, so the SJS is reduced incrementally. Furthermore, with the biofunction of the lateral pterygoid muscle, it is capable of pulling the articular disc inward and forward; therefore, the MJS with ADD with reduction was smaller than that with NADP. However, when the disc was irreversibly distorted, it could rotate medially, resulting in an increased MJS with ADD without reduction, which could be discovered by MRI. Because the mouth-opening status changes with progression from NADP to ADD with reduction to ADD without reduction, the disc should be placed in front of the condyle, resulting in limited mouth-opening ability, so the AJS is widened and the PJS is narrowed; nevertheless, when the limitation disappears during the later stage, the disc should be located in the neck of the condyle to create changes in the AJS and PJS.

The ROC analysis demonstrated that the CV and SJS could detect the morphological changes of the condyloid process during the progression from ADD with reduction and ADD without reduction and distinguish ADD from NADP. Additionally, the CSA can precisely assess the condyle size occurring with ADD with reduction, thereby distinguishing ADD with reduction from ADD without reduction. Therefore, the CV, CSA and SJS could be considered effective and persuasive biometric markers when evaluating the osseous structure of the TMJ in patients with ADD without reduction. Most importantly,

a mathematical model was generated for the first time for TMJ ADD prediction. The CV, SJS, and MJS had a significantly positive influence on the groups. Further calibration curves and nomograms could be applied to assess the agreement of the nomogram-predicted probability with the actual observed probability during future multicenter studies including a larger sample size.

Because our sample size was small, our findings should be verified by studies involving larger sample sizes and other morphological parameters. Furthermore, another limitation of the present investigation include the restricted population in the 3 groups, lack of sex and age matching, the potential association between these parameters of ADD and different age and sex distributions should be clarified. In addition, the sample size of men was smaller than that of women, reflecting the lower prevalence of TMJ ADD in men [37]. Longitudinal studies with sufficient male samples are needed to better understand the relationship between condylar volume and TMJ ADD. Although cross-sectional retrospective studies are important, compared to randomized clinical trials, they have less scientific evidences. The observational design limits the degree to which cause and effect relationships can be inferred from the associations observed; a longitudinal study would be more appropriate to assert a cause-effect relationship. Secondary research containing systematic reviews and meta-analyses are needed to further confirm our findings based on a reliable sample size in the future.

Conclusion

During this study, for the first time, we analyzed the effects of TMJ ADD on the biometric dimensions of the osseous structure by applying 3D stereoscopic models reconstructed based on the combination of MRI and CBCT. The CV, CSA, SJS, and MJS may be associated with the different disc displacement types, and the condyle in TMJ ADD exhibited altered dimensions. Therefore, they could be considered promising biometric markers for assessing the ADD status. This nomogram prediction model will help enable early diagnosis of TMJ ADD.

Abbreviations

ADD: Anterior disc displacement; ADDwR: Anterior disc displacement with reduction; ADDwoR: Anterior disc displacement without reduction; AJS: Anterior joint space; CBCT: Cone beam computed tomography; CSA: Condylar superficial area; CSA%: The proportion of the condylar superficial area in the articular fossa; CV: Condylar volume; CV%: The proportion of condylar volume in the articular fossa; FV: Fossa volume; FSA: Fossa superficial area; K-S: Kolmogorov–Smirnov; MJS: Medial joint space; MRI: Magnetic resonance imaging; NADP: Normal articular disc position; PJS: Posterior joint space; SJS: Superior joint space; TMJ: Temporomandibular joint.

Supplementary Information

The online version contains supplementary material available at <https://doi.org/10.1186/s12903-022-02438-1>.

Additional file 1: Table S1. Conditions that may mimic temporomandibular disc displacement without reduction.

Acknowledgements

We especially appreciate the support of Prof. Hui Liu (Department of Oral and Maxillofacial Surgery, Shanghai Stomatological Hospital & School of Stomatology, Shanghai Key Laboratory of Craniomaxillofacial Development and Diseases, Fudan University, Shanghai 200003, China), for the professional assistance to our work; Dr. Jialin Sun, from Department of Preventive Medicine, School of Public Health, Shihezi University, in statistical consultation; as well as Mr. Tao Zhang, from Xinjiang Operation 3D Intelligence and Technology Co., Ltd, in surveying and mapping software guidance.

Author contributions

Prof. ZCG conceptualized and designed the study, and critically revised the manuscript for important intellectual content. Dr. CXL conceptualized the study, designed the data collection, optimized the statistical methods and drafted the manuscript. XL and Prof. BL collected and integrated the clinical materials, took in charge of follow-up assignment, carried out the statistical analyses and reviewed the manuscript. XL and SJ supported MRI/CBCT information extraction and interpreted the images, coordinated and supervised imaging data acquisition. All authors approved the final manuscript as submitted and agree to be accountable for all aspects of the work. The requirements for authorship as stated earlier in this document have been met, and that each author believes that the manuscript represents honest work.

Funding

This study was funded by National Natural Science Foundation of China (grant number: 82160189); Tianshan Innovation Team of Xinjiang Uygur Autonomous Region (grant number: 2021D14001).

Availability of data and materials

The data that support the findings of this study are available from the First Affiliated Hospital of Xinjiang Medical University (the Stomatological Hospital of Xinjiang Medical University), but restrictions apply to the availability of these data, which were used under license for the current study, and so are not publicly available. Data are however available from the authors upon reasonable request and with permission of the authors' institute.

Declarations

Ethics approval and consent to participate

The present study was approved by the Ethics Committee of the First Affiliated Hospital of Xinjiang Medical University (approval no. K202108-25). Procedures operated in this research were completed in keeping with the standards set out in the Announcement of Helsinki and laboratory guidelines of research in China. Written informed consent was obtained from all patients.

Consent for publication

Not applicable.

Competing interests

The authors declare that they have no competing interests.

Author details

¹Oncological Department of Oral and Maxillofacial Surgery, Xinjiang Medical University Affiliated First Hospital, No.137 Liyushan South Road, Urumqi 830054, People's Republic of China. ²Department of Oral and Maxillofacial Radiology, Xinjiang Medical University Affiliated First Hospital, Urumqi 830054, People's Republic of China. ³School of Stomatology, Xinjiang Medical University, Urumqi 830011, People's Republic of China. ⁴Stomatological Research Institute of Xinjiang Uygur Autonomous Region, Urumqi 830054, People's Republic of China.

Received: 17 June 2022 Accepted: 7 September 2022
Published online: 12 September 2022

References

- Wieckiewicz M, Grychowska N, Wojciechowski K, Pelc A, Augustyniak M, Sleboda A, et al. Prevalence and correlation between TMD based on RDC/TMD diagnoses, oral parafunctions and psychoemotional stress in Polish university students. *Biomed Res Int*. 2014;2014:472346. <https://doi.org/10.1155/2014/472346>.
- Gauer RL, Semidey MJ. Diagnosis and treatment of temporomandibular disorders. *Am Fam Physician*. 2015;91:378–86.
- Pihut M, Gala A, Obuchowicz R, Chmura K. Influence of ultrasound examination on diagnosis and treatment of temporomandibular disorders. *J Clin Med*. 2022;11:1202. <https://doi.org/10.3390/jcm11051202>.
- Lazarin RD, Previdelli IT, Silva RD, Iwaki LC, Grossmann E, Filho LI. Correlation of gender and age with magnetic resonance imaging findings in patients with arthrogenic temporomandibular disorders: a cross-sectional study. *Int J Oral Maxillofac Surg*. 2016;45:1222–8. <https://doi.org/10.1016/j.ijom.2016.04.016>.
- Rammelsberg P, Pospiech PR, Jäger L, Pho Duc JM, Böhm AO, Gernet W. Variability of disk position in asymptomatic volunteers and patients with internal derangements of the TMJ. *Oral Surg Oral Med Oral Pathol Oral Radiol Endod*. 1997;83:393–9. [https://doi.org/10.1016/s1079-2104\(97\)90248-1](https://doi.org/10.1016/s1079-2104(97)90248-1).
- Marpaung C, van Selms MKA, Lobbezoo F. Temporomandibular joint anterior disc displacement with reduction in a young population: prevalence and risk indicators. *Int J Paediatr Dent*. 2019;29:66–73. <https://doi.org/10.1111/ipd.12426>.
- Coombs MC, Petersen JM, Wright GJ, Lu SH, Damon BJ, Yao H. Structure-function relationships of temporomandibular retrodiscal tissue. *J Dent Res*. 2017;96:647–53. <https://doi.org/10.1177/0022034517696458>.
- Ertem SY, Konarlı FN, Ercan K. Does incidence of temporomandibular disc displacement with and without reduction show similarity according to MRI results? *J Maxillofac Oral Surg*. 2020;19:603–8. <https://doi.org/10.1007/s12663-019-01322-w>.
- de Paiva Bertoli FM, Bruzamin CD, de Almeida Kranz GO, Losso EM, Brancher JA, de Souza JF. Anxiety and malocclusion are associated with temporomandibular disorders in adolescents diagnosed by RDC/TMD. A cross-sectional study. *J Oral Rehabil*. 2018;45:747–55. <https://doi.org/10.1111/joor.12684>.
- Sato S, Sakamoto M, Kawamura H, Motegi K. Long-term changes in clinical signs and symptoms and disc position and morphology in patients with nonreducing disc displacement in the temporomandibular joint. *J Oral Maxillofac Surg*. 1999;57:23–9. [https://doi.org/10.1016/s0278-2391\(99\)90625-0](https://doi.org/10.1016/s0278-2391(99)90625-0).
- Sato S, Kawamura H, Nagasaka H, Motegi K. The natural course of anterior disc displacement without reduction in the temporomandibular joint: follow-up at 6, 12, and 18 months. *J Oral Maxillofac Surg*. 1997;55:234–8. [https://doi.org/10.1016/s0278-2391\(97\)90531-0](https://doi.org/10.1016/s0278-2391(97)90531-0).
- Cai XY, Jin JM, Yang C. Changes in disc position, disc length, and condylar height in the temporomandibular joint with anterior disc displacement: a longitudinal retrospective magnetic resonance imaging study. *J Oral Maxillofac Surg*. 2011;69:e340–6. <https://doi.org/10.1016/j.joms.2011.02.038>.
- Zhuo Z, Cai X, Xie Q. Is anterior disc displacement without reduction associated with temporomandibular joint condylar height in juvenile patients younger than 20 years? *J Oral Maxillofac Surg*. 2015;73:843–9. <https://doi.org/10.1016/j.joms.2014.12.013>.
- Sato S, Takahashi K, Kawamura H, Motegi K. The natural course of non-reducing disc displacement of the temporomandibular joint: changes in condylar mobility and radiographic alterations at one-year follow up. *Int J Oral Maxillofac Surg*. 1998;27:173–7. [https://doi.org/10.1016/s0901-5027\(98\)80004-0](https://doi.org/10.1016/s0901-5027(98)80004-0).
- Taşkaya-Yılmaz N, Oğütçen-Toller M. Magnetic resonance imaging evaluation of temporomandibular joint disc deformities in relation to type of disc displacement. *J Oral Maxillofac Surg*. 2001;59:860–5. <https://doi.org/10.1053/joms.2001.25015>.
- Lee PP, Stanton AR, Hollender LG. Greater mandibular horizontal condylar angle is associated with temporomandibular joint osteoarthritis. *Oral Surg Oral Med Oral Pathol Oral Radiol*. 2017;123:502–7. <https://doi.org/10.1016/j.oooo.2016.12.008>.
- Torres MG, Crusó-Rebello IM, Rosário M, Albuquerque MC, Campos PS. Morphometric features of the mandibular condyle and association with disk abnormalities. *Oral Surg Oral Med Oral Pathol Oral Radiol*. 2016;121:566–72. <https://doi.org/10.1016/j.oooo.2016.01.020>.
- Westesson PL, Bifano JA, Tallents RH, Hatala MP. Increased horizontal angle of the mandibular condyle in abnormal temporomandibular joints. A magnetic resonance imaging study. *Oral Surg Oral Med Oral Pathol*. 1991;72:359–63. [https://doi.org/10.1016/0030-4220\(91\)90233-3](https://doi.org/10.1016/0030-4220(91)90233-3).
- Patel S, Durack C, Abella F, Shemesh H, Roig M, Lemberg K. Cone beam computed tomography in endodontics - a review. *Int Endod J*. 2015;48:3–15. <https://doi.org/10.1111/iej.12270>.
- Reiter S, Goldsmith C, Emodi-Perlman A, Friedman-Rubin P, Winocur E. Masticatory muscle disorders diagnostic criteria: the American Academy of orofacial pain versus the research diagnostic criteria/temporomandibular disorders (RDC/TMD). *J Oral Rehabil*. 2012;39:941–7. <https://doi.org/10.1111/j.1365-2842.2012.02337.x>.
- Hu YK, Yang C, Xie QY. Changes in disc status in the reducing and nonreducing anterior disc displacement of temporomandibular joint: a longitudinal retrospective study. *Sci Rep*. 2016;6:34253. <https://doi.org/10.1038/srep34253>.
- Liu MQ, Zhang XW, Fan WP, He SL, Wang YY, Chen ZY. Functional changes of the lateral pterygoid muscle in patients with temporomandibular disorders: a pilot magnetic resonance images texture study. *Chin Med J (Engl)*. 2020;133:530–6. <https://doi.org/10.1097/CM9.0000000000000658>.
- Ahmed J, Sujir N, Shenoy N, Binnal A, Ongole R. Morphological assessment of TMJ spaces, mandibular condyle, and glenoid fossa using cone beam computed tomography (CBCT): a retrospective analysis. *Indian J Radiol Imaging*. 2021;31:78–85. <https://doi.org/10.1055/s-0041-1729488>.
- Zhang Y, Xu X, Liu Z. Comparison of morphologic parameters of temporomandibular joint for asymptomatic subjects using the two-dimensional and three-dimensional measuring methods. *J Healthc Eng*. 2017;2017:5680708. <https://doi.org/10.1155/2017/5680708>.
- Jeon EY, Ahn HN, Park JT. Morphological analysis of the temporomandibular joint in patients with malocclusion using 2D and 3D measuring methods. *Iran J Public Health*. 2020;49:1796–8. <https://doi.org/10.18502/ijph.v49i9.4101>.
- Kurita H, Uehara S, Yokochi M, Nakatsuka A, Kobayashi H, Kurashina K. A long-term follow-up study of radiographically evident degenerative changes in the temporomandibular joint with different conditions of disk displacement. *Int J Oral Maxillofac Surg*. 2006;35:49–54. <https://doi.org/10.1016/j.ijom.2005.04.004>.
- Ueki K, Moroi A, Sotobori M, Ishihara Y, Marukawa K, Yoshizawa K, et al. Changes in temporomandibular joint and ramus after sagittal split ramus osteotomy in mandibular prognathism patients with and without asymmetry. *J Craniomaxillofac Surg*. 2012;40:821–7. <https://doi.org/10.1016/j.jcms.2012.03.003>.
- Cevidanes LH, Hajati AK, Paniagua B, Lim PF, Walker DG, Palconet G, et al. Quantification of condylar resorption in temporomandibular joint osteoarthritis. *Oral Surg Oral Med Oral Pathol Oral Radiol Endod*. 2010;110:110–7. <https://doi.org/10.1016/j.tripleo.2010.01.008>.
- Goncalves JR, Wolford LM, Cassano DS, da Porciuncula G, Paniagua B, Cevidanes LH. Temporomandibular joint condylar changes following maxillomandibular advancement and articular disc repositioning. *J Oral Maxillofac Surg*. 2013;71(1759):e1–15. <https://doi.org/10.1016/j.joms.2013.06.209>.
- Yang HJ, Hwang SJ. Change in condylar position in posterior bending osteotomy minimizing condylar torque in BSSRO for facial asymmetry. *J Craniomaxillofac Surg*. 2014;42:325–32. <https://doi.org/10.1016/j.jcms.2013.05.021>.
- Chang MS, Choi JH, Yang IH, An JS, Heo MS, Ahn SJ. Relationships between temporomandibular joint disk displacements and condylar volume. *Oral Surg Oral Med Oral Pathol Oral Radiol*. 2018;125:192–8. <https://doi.org/10.1016/j.oooo.2017.11.001>.
- Seo BY, An JS, Chang MS, Huh KH, Ahn SJ. Changes in condylar dimensions in temporomandibular joints with disk displacement. *Oral Surg Oral Med Oral Pathol Oral Radiol*. 2020;129:72–9. <https://doi.org/10.1016/j.oooo.2019.04.010>.

33. Miao Z, Wang XD, Mao LX, Xia YH, Yuan LJ, Cai M, et al. Influence of temporomandibular joint disc displacement on mandibular advancement in patients without pre-treatment condylar resorption. *Int J Oral Maxillofac Surg*. 2017;46:328–36. <https://doi.org/10.1016/j.ijom.2016.08.011>.
34. Han K, Kim MC, Kim YJ, Song Y, Tae I, Ryu JJ, et al. A long-term longitudinal study of the osteoarthritic changes to the temporomandibular joint evaluated using a novel three-dimensional superimposition method. *Sci Rep*. 2021;11:9389. <https://doi.org/10.1038/s41598-021-88940-y>.
35. Seo BY, Huh KH, An JS, Chang MS, Ahn SJ. Relationship of computed tomography-verified degenerative condylar morphology with temporomandibular joint disk displacement and sex. *Oral Surg Oral Med Oral Pathol Oral Radiol*. 2021;132:93–103. <https://doi.org/10.1016/j.oooo.2021.03.021>.
36. Mercuri LG, Handelman CS. Idiopathic condylar resorption: what should we do? *Oral Maxillofac Surg Clin North Am*. 2020;32:105–16. <https://doi.org/10.1016/j.coms.2019.09.001>.
37. Nebbe B, Major PW, Prasad NG. Adolescent female craniofacial morphology associated with advanced bilateral TMJ disc displacement. *Eur J Orthod*. 1998;20:701–12. <https://doi.org/10.1093/ejo/20.6.701>.

Publisher's Note

Springer Nature remains neutral with regard to jurisdictional claims in published maps and institutional affiliations.

Ready to submit your research? Choose BMC and benefit from:

- fast, convenient online submission
- thorough peer review by experienced researchers in your field
- rapid publication on acceptance
- support for research data, including large and complex data types
- gold Open Access which fosters wider collaboration and increased citations
- maximum visibility for your research: over 100M website views per year

At BMC, research is always in progress.

Learn more biomedcentral.com/submissions

